

Figure (1): Indication of ventilation in studied neonates.

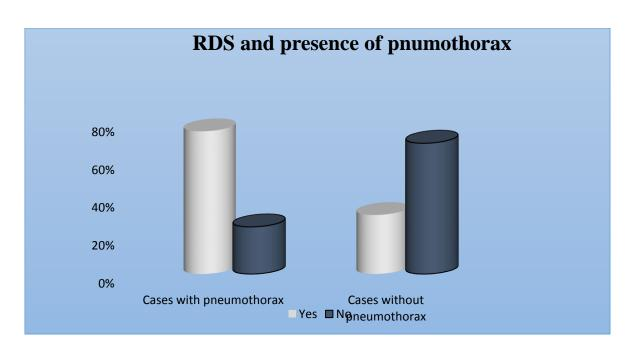

Figure (2): RDS in studied neonates with and without pneumothorax.

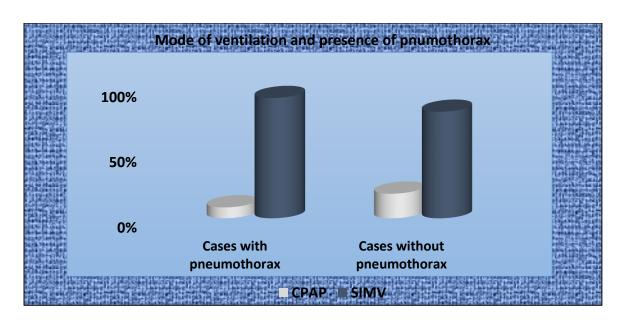

Figure (3): Mode of ventilation in studied neonates with and without pneumothorax.